## Virtual Ophthalmology Exams Assessment

**BC Virtual Health Grand Rounds** 

Heather O'Donnell MD FRCSC

General Ophthalmology, Providence Health



How you want to be treated.



# **30 min Outline**

#### What I will talk about:

- Identify important eye pathologies that commonly present to primary care
- Distinguish eye pathologies that should not be treated virtually
- Employ virtual eye assessments
- Manage treatment initiation for virtual patients
- Recognize when patients need urgent referral

#### History

- HPI: Location, onset, severity, timing, aggravating, alleviating
- Vision, irritation, pain, epiphora, redness.

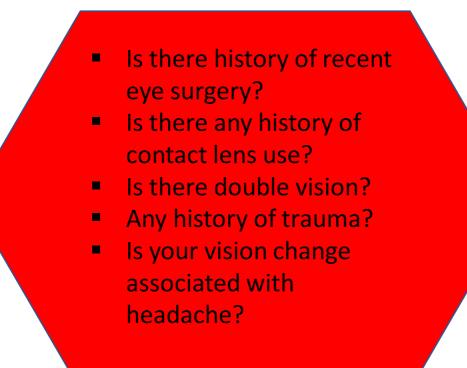

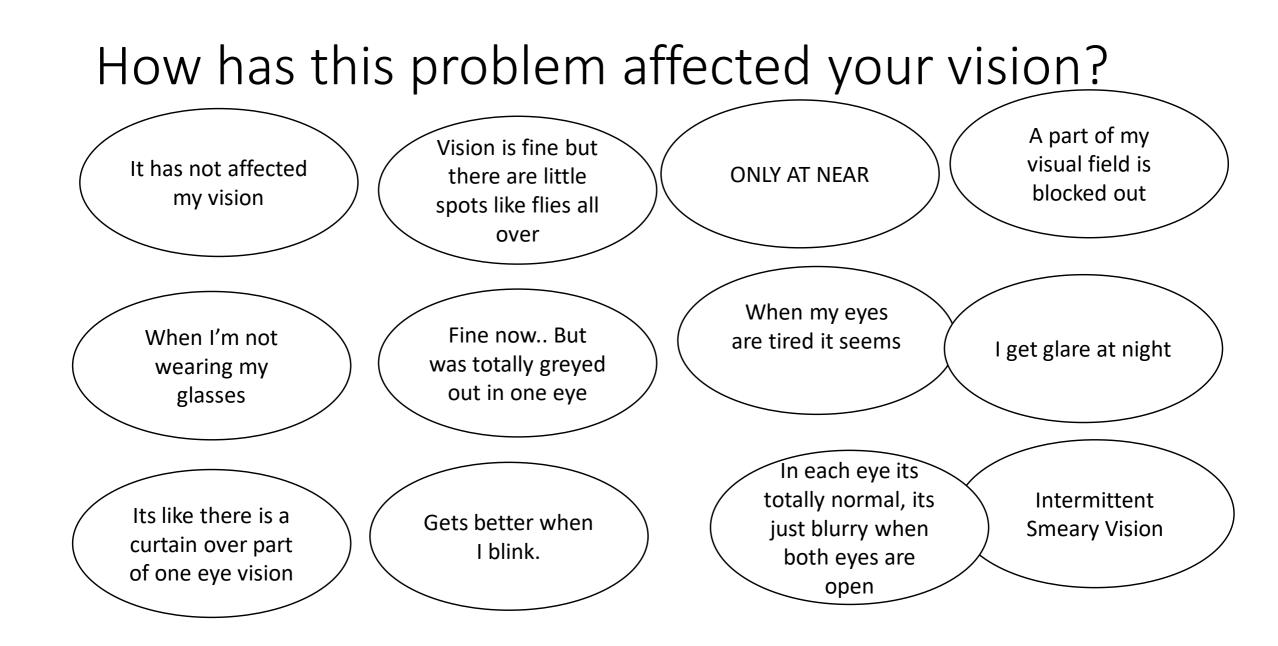

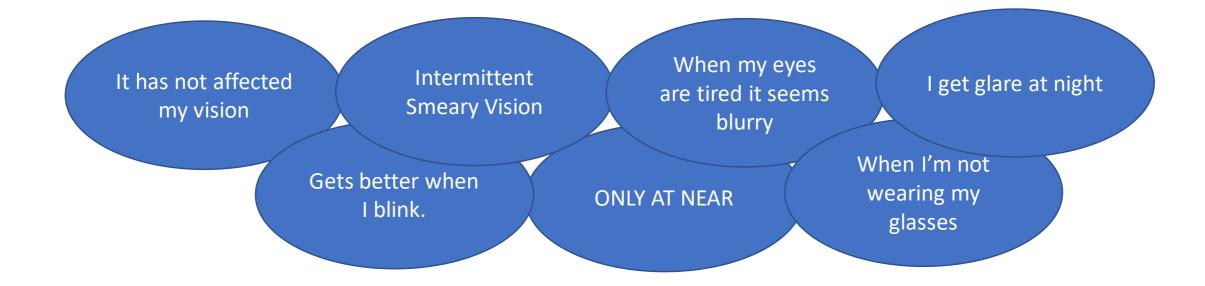

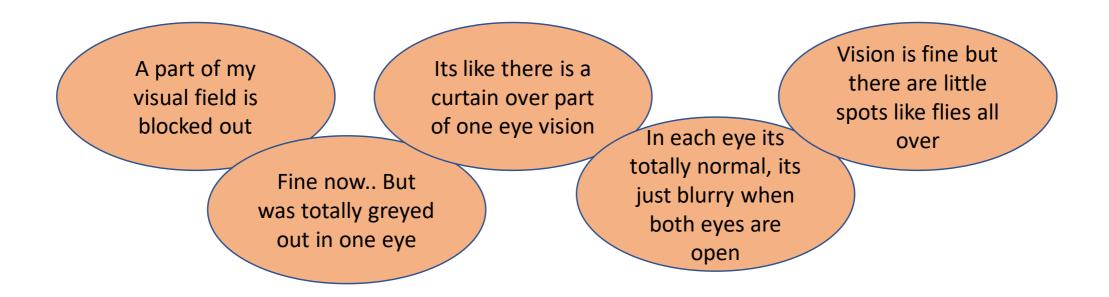

# When the tear film or corneal epithelium is disrupted the vision change is often transient!



#### The Anatomy that matters

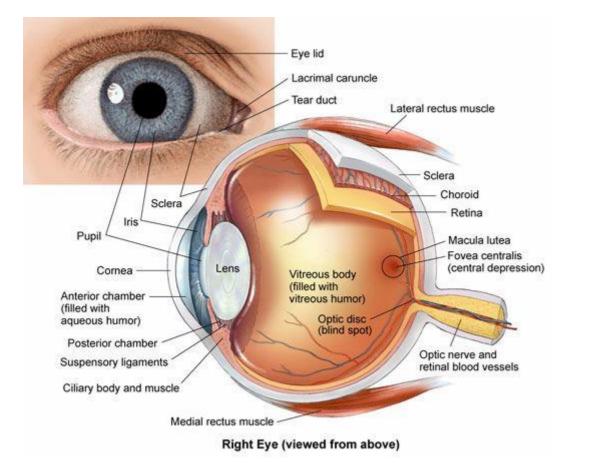

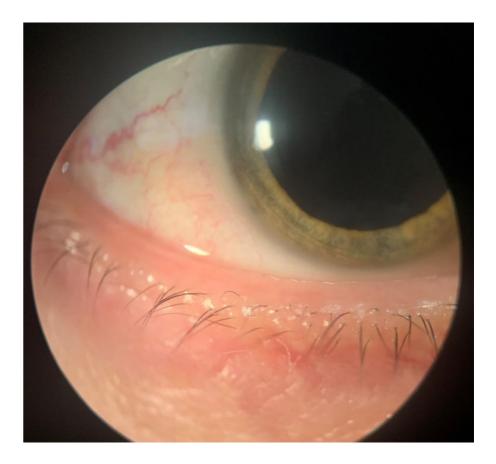

Improving the tear film is the safest and most effective ophthalmic treatment you can offer your patients.



## Twice Daily Routine – Follow-up if not better

- 1. Warm Compresses
- 2. Gently clean the lash margins with some mild dilute soap
- 3. Gentle pressure on the lids
- 4. Artificial tears

Do not refer unless this routine has failed! Too many appointlessments!











CANDOR VISION



28 year old with 1 week history of redness and irritation, now an eyelid nodule

Management same as previous. If chronic and recurrent add Abx ung and Doxy PO

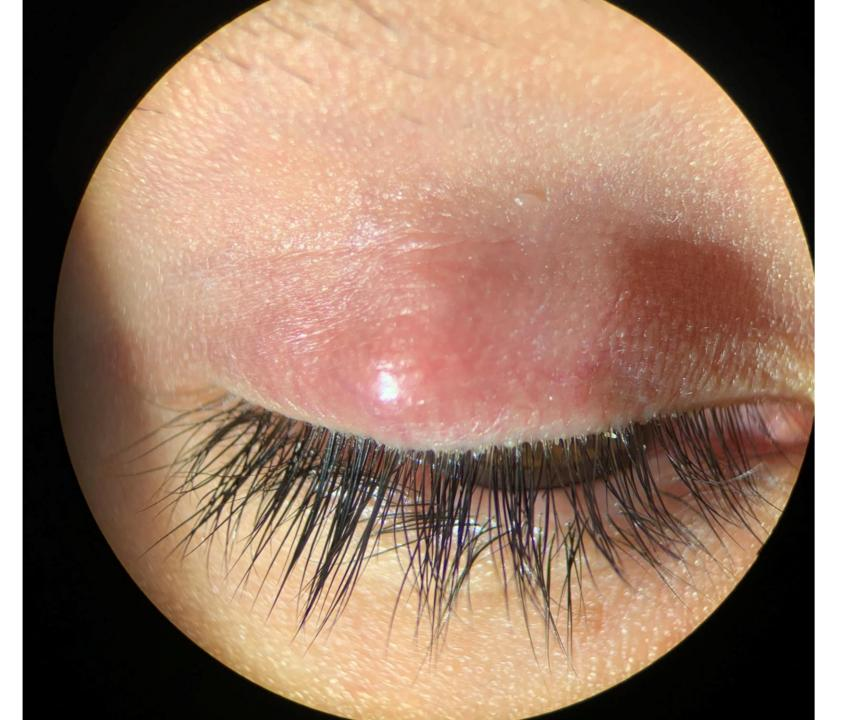

## Hot Tip!

- If your patient is a contact lens wearer and has a complaint of eye redness, discomfort +/- blurred vision
- The cause is the contact lenses
- Your patients will refute this!
- D/C Contact lens use immediately!
- Topical Abx, Lubricating drops, Lid Care! Close follow-up.

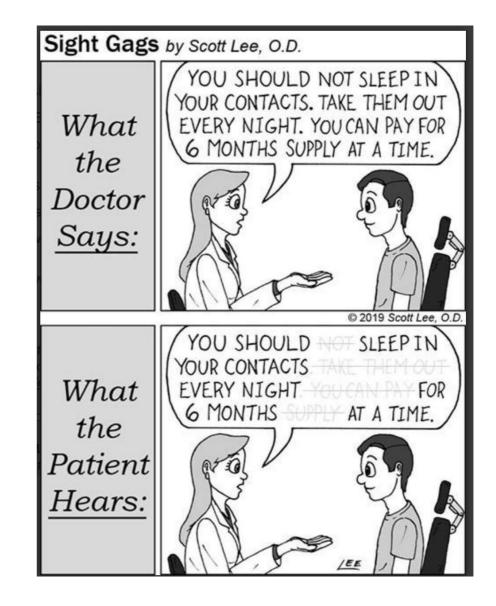

#### What about the vision loss presentations?

 Patients with vision loss (total or persistent) need in person assessment.

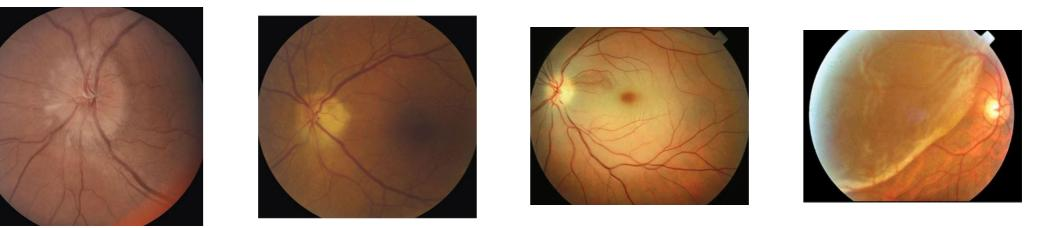

Non-arteritic Ischemic optic neuropathy CRAO Ischemic Optic Neuropathy

#### **Retinal Detachment**

## Painless Sudden vision loss

- SEND TO THE EMERGENCY DEPARTMENT OR CALL ON CALL OPHTHALMOLOGY
- GIANT CELL ARTERITIS CAN PRESENT AS AION, DOUBLE VISION OR CRAO!!! IF YOUR PATIENT IS OLD WITH ANY OF THESE, ORDER THE CRP AND SEND TO EMERGENCY!

#### When to log onto Facetime??

- You have made the diagnosis by history and want visual confirmation. Chalazion
  - Subconjunctival Hemorrhage
- You want to endlessly frustrate yourself with a two hour attempt at a vision check.

#### Virtual Eye Exam

- Cover one eye and look at a door frame.
  - Is it straight horizontally and vertically, are there breaks or waves
- Now Switch to the other eye... How is it different.
- Try reading newsprint with one eye at a time then with both eyes open.
- If you want to be a hero... monocular assessment of something bright red. If a patient reports red desaturation it is specific but not sensitive.

Always remember the critical elements of an exam you cannot test virtually:

- Pupils
- Pressure
- Eye Movements
- Visual Fields

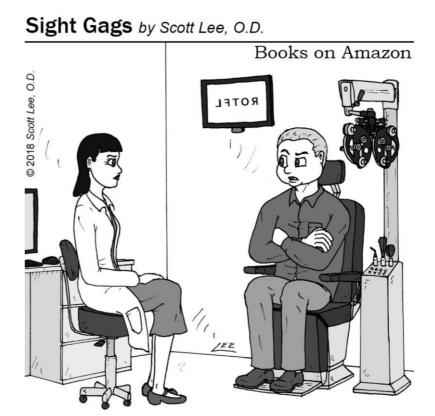

"Are you sure I have glaucoma? I took an online vision test and it said my eyes are fine."

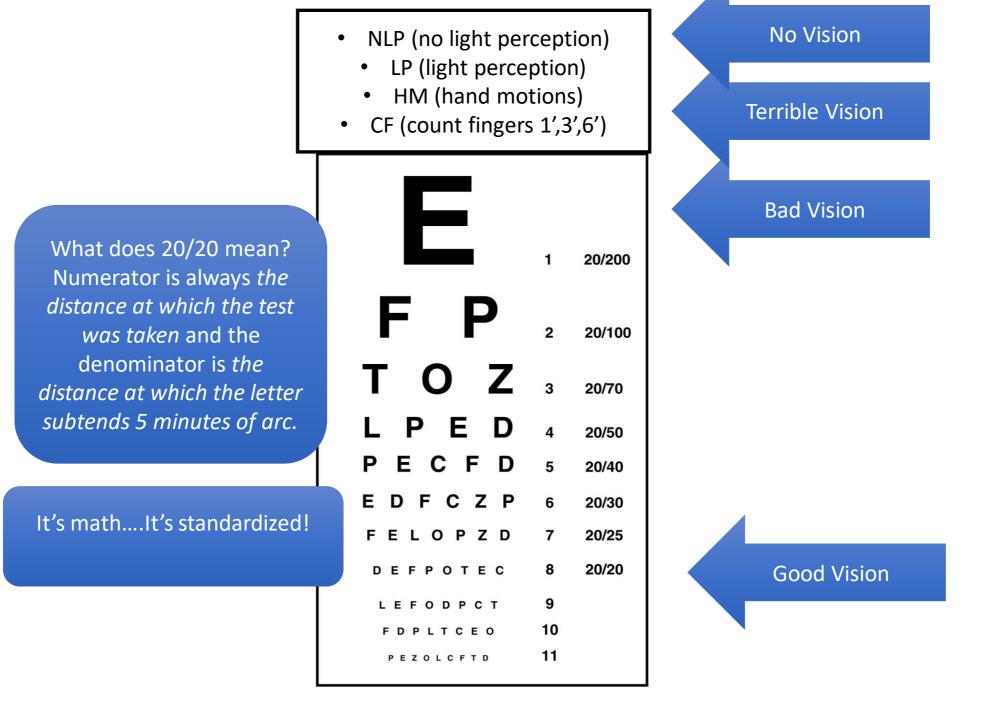

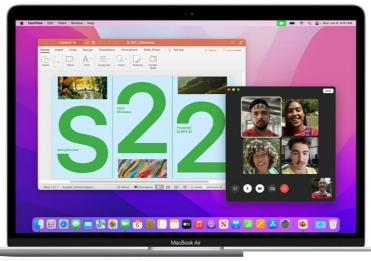



#### iPhone 12 mini



iPhone 14 Pro Max

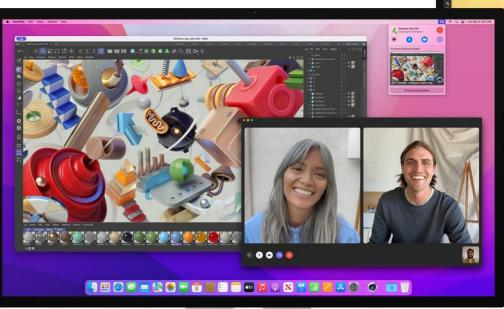

#### Key Take Aways

- If your patient has new painless vision loss they need an emergent, IN PERSON, assessment.
- Your history is critical
- Warm compresses, lid care and artificial tears can and should be employed as a first line of many ocular surface conditions.



#### References & Links

- <u>Samanta A; Mauntana S; Barsi Z; Yarlagadda B; Nelson PC</u>, Is your vision blurry? A systematic review of home-based visual acuity for telemedicine. J Telemed Telecare.
- <u>https://www.brightfocus.org/macular/news/amsler-grid-eye-test</u>
- <u>www.vancovuerophtho.com</u>
- https://www.vancouverophtho.com/\_files/ugd/5f48d7\_9d427c622308451c9ec0b23a979c4545.pdf